# INTERVENTIONAL RADIOLOGY

TECHNICAL NOTE



# Simultaneous proximal embolic protection and inferior vena cava mechanical thrombectomy using the FlowTriever system

Nikitha Murali Nariman Nezami Igor Latich Jeffrey Brown Hamid Mojibian

From the Division of Interventional Radiology, Department of Radiology and Biomedical Imaging (N.M., N.N., I.L., J.B., H.M. Anniel, mojibian@yale. edu) Yale School of Medicine, New Haven, United States; Division of Vascular and Interventional Radiology, Department of Radiology and Radiological Sciences (N.N.), Johns Hopkins Hospital, Baltimore, United States.

Received 04 September 2019; revision requested 01 October 2019; last revision received 18 October 2019; accepted 28 October 2019.

Published online 13 March 2020.

DOI 10.5152/dir.2019.19458

ABSTRACT

Interventional radiologists have the unique ability to apply their imaging knowledge, wide scope of technical skills, and use of innovative technologies to comprehensively address the percutaneous management of the thromboembolic disease processes. This report illustrates successful management of a thrombosed inferior vena cava (IVC), while protecting against possible pulmonary embolism. Here, we present a 49-year-old female with stage IIIB ovarian cancer who presented with severe bilateral lower extremity edema and anasarca in the setting of occlusive thrombus of IVC. The thrombus was the result of compression from a large hepatic hematoma which gradually developed after radical hysterectomy. A new mechanical thrombectomy device approved for use in pulmonary embolism, Inari FlowTriever catheter, was used off-label to remove the clot. The self-expanding mesh discs in the Inari FlowTriever catheter were utilized to protect against pulmonary embolism while percutaneously draining the hepatic hematoma and alleviating the IVC compression. The IVC was largely patent at the end of the procedure, and the patient experienced complete resolution of her symptoms. This case report demonstrates the successful and safe off-label use of a new mechanical thrombectomy device approved for pulmonary embolism thrombectomy in the IVC and illustrates a novel application of the nitinol mesh discs in the device as proximal embolic protection.

In the last 20 years, advances in endovascular techniques have enabled interventional radiologists to play a critical role in the management of patients with venous thromboembolic (VTE) disease, including deep vein thrombosis (DVT) and pulmonary embolism. Image-guided endovascular treatments include catheter-directed thrombolysis, placement of inferior vena cava (IVC) filters, and percutaneous mechanical thrombectomy. Interventional radiologists have the capability to perform all these interventions alongside any other necessary percutaneous treatment (1, 2). In May 2018, the Inari FlowTriever System (Inari Medical) was FDA approved for mechanical thrombectomy of pulmonary embolism. This device was approved based on the results of the FLARE study, a prospective multi-institutional study of 106 patients that demonstrated the Inari FlowTriever System is safe and effective at facilitating mechanical thrombectomy in patients with acute, intermediate-risk pulmonary embolism (3). The system consists of two main components: a 20 F 95 cm long, Triever20 catheter (formerly known as the Aspiration Guide Catheter), used for clot aspiration and a separate FlowTriever catheter with three self-expanding nitinol mesh discs near the tip of the catheter for removal of adherent clots. While formally indicated for pulmonary arterial thrombectomy, the system can be utilized in any other large vessel. Here, we illustrate the safe and effective application of the FlowTriever system within the IVC. Additionally, we demonstrated the novel use of the system's nitinol mesh discs as an intraprocedural proximal embolic protection to reduce the risk of pulmonary embolism during IVC thrombectomy.

## Technique

A 49-year-old female with stage IIIB ovarian cancer was treated with total abdominal hysterectomy and bilateral oophorectomy and partial resection of the colon. Three weeks postoperatively, the patient developed a large subcapsular hepatic hematoma that expanded

You may cite this article as: Murali N, Nezami N, Latich I, Brown J, Mojibian H. Simultaneous proximal embolic protection and inferior vena cava mechanical thrombectomy using the FlowTriever system. Diagn Interv Radiol 2020; 26:345–348.

over the following month. At this point, she acutely developed significant lower extremity anasarca and acute kidney injury, which was found on computed tomography (CT) of the abdomen and pelvis to be from an occlusive IVC thrombus (Fig. 1a). The etiology of the thrombus was presumed to be secondary to the mass effect of the hepatic hematoma over the proximal IVC. The patient had medical contraindications to anticoagulation, and most significantly a recent history of gastrointestinal bleeding. Interventional radiology was consulted for possible drainage of the liver hematoma and management of the IVC thrombosis. The patient was consented for hepatic drain placement, aspiration thrombectomy, and IVC filter placement.

First, a 12 F drainage catheter was placed into the hepatic hematoma under ultrasound and fluoroscopic guidance. The catheter was clamped to prevent decompression of the collection and IVC prior to thrombus removal. The right common femoral vein was accessed with a 6 F sheath under ultrasound and fluoroscopy. Venography demonstrated complete occlusion of the IVC just central to the iliac confluence extending to the level of hepatic IVC as well as proximal iliac veins, consistent with findings on a prior CT venogram (Fig. 1b).

In order to gain access superior to the occlusion, the right internal jugular (IJ) vein was then accessed. An Amplatz wire was advanced into the IJ, snared in the right atrium, and pulled down into the right common iliac vein. Subsequently, a 12 F 30 cm sheath was advanced into the superior aspect of the hepatic IVC through the IJ. The FlowTriever catheter was then deployed to expose two discs, which would serve as a

### Main points

- External compression from any mass in the liver could potentially result in IVC stenosis/ occlusion, which could get complicated by thrombosis.
- Percutaneous mechanical thrombectomy is efficient for occlusive thrombosis.
- While the Triever20 catheter of the recently FDA approved FlowTriever system can be used for aspiration mechanical thrombectomy, concurrent deployment of the FlowTriever catheter's mesh discs superior to the site of occlusion can serve as proximal embolic protection during aspiration until it is safe to place an IVC filter.

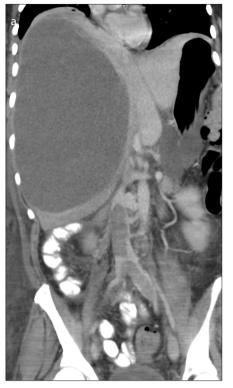

Figure 1. a, b. Abdominopelvic CT image (a) reveals severe obstructive mass effect from the patient's large hepatic hematoma on the suprarenal IVC. The venogram (b) shows occlusion of the IVC.

proximal embolic protection during the aspiration thrombectomy (Fig. 2).

Returning to the groin, the Triever20 catheter was advanced through the right common femoral vein sheath. Several aspirations were made with a marked reduction in clot burden and improved patency of the IVC observed on venograms. As flow within the IVC improved, the mass effect from the hepatic hematoma became apparent; the collection was compressing the suprarenal IVC. A small amount of eccentric clot, likely chronic, remained along the right wall of the IVC near the right renal vein. The remainder of the IVC was largely patent. After complete removal of the acute thrombus in the IVC, the hematoma was decompressed by unclamping the drainage catheter. The FlowTriever disc was exchanged for a Gunther-Tulip IVC. The filter was deployed in patent suprarenal portion of IVC, but it was not detached from the delivery system. The hematoma was further drained, which allowed repositioning of the IVC filter to a more distal segment of the IVC. The unique

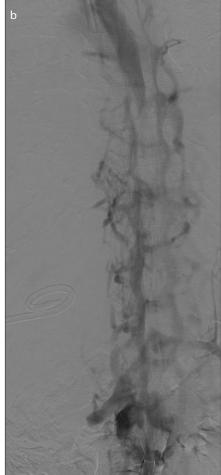

design of the Gunter Tulip filter allows temporary deployment, while keeping the filter attached to the delivery sheet (Fig. 3). The patient tolerated the procedure well and her edema improved post-procedurally within the next 48 hours, with complete restoration of renal function within three weeks. Multiple follow-up CT venograms showed patency of IVC with no recurrent thrombus without the need for anticoagulation.

## Discussion

Systemic anticoagulation therapy is still considered the mainstay treatment for an IVC thrombus. In patients with contraindications to anticoagulation such as bleeding risk as seen in this patient, interventional treatments may be considered. While catheter-directed thrombolysis is a safer alternative to systemic thrombolysis, mechanical thrombectomy is often favored relative to catheter-directed thrombolysis for thromboses in the IVC, as lysis times are often prolonged in the IVC given the higher

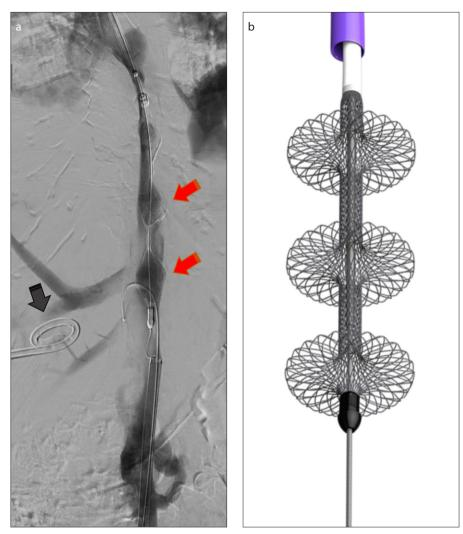

**Figure 2. a, b.** Fluoroscopy image (**a**) shows deployment of the FlowTriever catheter discs (*red arrows*) proximal to thrombus as proximal embolic protection. *Black arrow* illustrates the drainage catheter placed in hepatic hematoma. The schematic figure (**b**) shows the FlowTriever catheter discs in fully opened configuration. The FlowTriever catheter comes in four sizes of a trio of self-expanding nitinol mesh discs near the tip of the catheter, which are used for mechanical clot capture and retrieval through the Triever20.

clot burden compared with femoral or popliteal veins (4). Interventional radiologists are uniquely positioned to manage these patients as they are able to retrieve clots, place IVC filters, and perform other necessary percutaneous interventions within a single session, as was done for this patient.

The interventional management of a patient with an occlusive IVC thrombus poses a challenging dilemma of balancing risks of embolism versus benefits of thrombectomy. Aspiration of the thrombus without proximal protection poses the risk of causing a pulmonary or renal vein embolism (5). However, deployment of an IVC filter upstream of a known occlusive thrombus is not ideal, as a thrombosed IVC filter can produce similar symptoms to the occlusive clot itself and can be difficult to retrieve. An ideal solution would be to deploy a temporary embolic protection device upstream of the occlusion to protect the lungs, which can be replaced with a traditional IVC filter after aspiration thrombectomy is complete. In this case, the Inari FlowTriever system discs were repurposed to serve as such proximal embolic protection. The mesh discs are designed to engage clot and are designed to be safely removed through the sheath with clot in place, as opposed to a thrombosed IVC filter. In the event that the FlowTriever mesh discs are not available, partial deployment of a large Amplatz vascular plug or WALLSTENT as well as partial deployment of a Gunther-Tulip filter without complete release could be considered

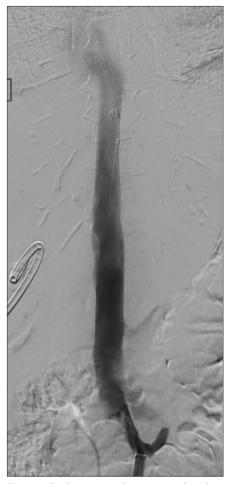

**Figure 3.** Final venogram demonstrates largely patent IVC with small burden of residual chronic clot in the distal IVC.

as an alternative option. The plug could be unsheathed without being released and re-sheathed after thrombectomy. However, the additional cost of a plug or WALLSTENT and the specific design of the FlowTriever discs to effectively engage with clot make the built-in device nitinol mesh discs a favorable alternative.

The Inari FlowTriever system consists of a 20 F 95 cm long Triever20 catheter used for clot aspiration through a 60 cc self-locking syringe and the FlowTriever catheter (6). The FlowTriever catheter comes in four sizes of a trio of self-expanding nitinol mesh discs near the tip of the catheter, which are used for mechanical clot capture and retrieval through the Triever20. Typically, the Triever20 is advanced over a wire just proximal to the site of the thrombus. The FlowTriever catheter is then advanced through the Triever20. In this case, the Triever20 catheter was used to aspirate clot while the FlowTriever catheter discs were

deployed superior to the clot. Since the nitinol mesh discs are engineered to expand to fill the lumen of the vessel and engage with clots, we posited that they would serve as an effective failsafe in the event of unintended embolism during thrombectomy. The highest risk for embolism was when the hepatic hematoma was decompressed, relieving compression of the IVC filter and rapidly altering flow resistance. Once a significant clot burden was removed, the FlowTriever catheter was removed from the internal jugular access and reintroduced through the Triever20 at the groin. The discs were deployed again, this time within the remaining thrombus.

Aside from the off-label application of the FlowTriever system, several other mechanical thrombectomy devices can be used to treat caval thromboses. To be effectively applied within the IVC, thrombectomy systems must be large enough to fit within a large diameter vessel (the IVC averages 15-17 mm) and maneuver well within the IVC's distensible vessel walls. Each system has its advantages and limitations; the FlowTriever system is primarily limited by its large size which requires access through femoral vein. The CleanerXT/Cleaner15 (Argon Medical Devices) is comprised of a rotating S-wire and the drive motor with a side port which allows infusion of thrombolytics or contrast media. While effective at clearing thrombus,

this device can potentially cause emboli (7). Similarly, the AngioJet Rheolytic Thrombectomy system (Boston Scientific) may be less effective in the IVC due to the large vessel size (8). The AngioVac system (AngioDynamics) creates a suction vortex, facilitating the removal of large amounts of thrombus. However, the stiffness of the cannula may cause difficulty when advancing the device into the IVC and it requires perfusion setup (9).

In conclusion, percutaneous mechanical thrombectomy is a useful intervention for occlusive thromboses performed by interventional radiologists and other interventional physicians. The FlowTriever is a new FDA approved device for pulmonary embolism aspiration mechanical thrombectomy that is also effective in the IVC. Deployment of the catheter mesh discs superior to the site of occlusion intraprocedurally can serve as proximal embolic protection during aspiration until it is safe to place an IVC filter.

#### **Conflict of interest disclosure**

The authors declared no conflicts of interest.

#### References

- Mehrzad H, Freedman J, Harvey JJ, Ganeshan A. The role of interventional radiology in the management of deep vein thrombosis. Postgrad Med J 2013; 89:157–164. [Crossref]
- 2. Dudzinski DM, Giri J, Rosenfield K. Interventional treatment of pulmonary embolism. Circ Cardiovasc Interv 2017;10:e004345. [Crossref]

- Tu T, Toma C, Tapson VF, Adams C, Jaber WA, Silver M, et al. A prospective, single-arm, multicenter trial of catheter-directed mechanical thrombectomy for intermediate-risk acute pulmonary embolism: The FLARE Study. JACC Cardiovasc Interv 2019; 12:859–869. [Crossref]
- Golowa Y, Warhit M, Matsunaga F, Cynamon J. Catheter directed interventions for inferior vena cava thrombosis. Cardiovasc Diagn Ther 2016; 6:612–622. [Crossref]
- Protack CD, Bakken AM, Patel N, Saad WE, Waldman DL, Davies MG. Long-term outcomes of catheter directed thrombolysis for lower extremity deep venous thrombosis without prophylactic inferior vena cava filter placement. J Vasc Surg 2007; 45:992–997. [Crossref]
- Tu T. A prospective, singe-arm, multicenter trial of catheter-directed mechanical thrombectomy for intermediate-risk acute pulmonary embolism: The FLARE Study. The Society of Angiography and Interventions Annual Scientific Sessions; 04/27/2018; San Diego, CA2018.
- Bozkurt A, Kirbas I, Kosehan D, Demircelik B, Nazli Y. Pharmacomechanical thrombectomy in the management of deep vein thrombosis using the cleaner device: an initial single-center experience. Ann Vasc Surg 2015; 29:670–674. [Crossref]
- Cynamon J, Stein EG, Dym RJ, Jagust MB, Binkert CA, Baum RA. A new method for aggressive management of deep vein thrombosis: retrospective study of the power pulse technique. J Vasc Interv Radiol 2006; 17:1043–1049. [Crossref]
- Smith SJ, Behrens G, Sewall LE, Sichlau MJ. Vacuum-assisted thrombectomy device (AngioVac) in the management of symptomatic iliocaval thrombosis. J Vasc Interv Radiol 2014; 25:425–430. [Crossref]